

1-MINUTE CONSULT

Mark Radetic, MD

Department of Internal Medicine,
Cleveland Clinic

Robert DeVita, MD

Department of Radiology,
University Hospitals
Cleveland Medical Center,
Cleveland, OH

John Haaga, MD

Department of Radiology,
University Hospitals
Cleveland Medical Center,
Cleveland, OH



BRIEF ANSWERS
TO SPECIFIC
CLINICAL
QUESTIONS

Q: When is contrast needed for abdominal and pelvic CT?

A: Computed tomography (CT) is one of the most frequently utilized imaging modalities in medicine due to its ability to evaluate for a wide range of pathologies. The use of contrast agents, intravenous (IV) or oral, improves image quality by further delineating anatomical structures. However, contrast enhancement is not always necessary and does come with some risks. The appropriateness of contrast enhancement usually depends on the suspected diagnosis. In cases in which the diagnosis is uncertain, administration of contrast is reasonable, although the benefits should be weighed against any potential risks.

■ INTRAVENOUS CONTRAST

All modern IV contrast agents are iodine-based. The iodine causes increased absorption and scattering of the incoming radiation, which serves to increase the attenuation or “brightness” of the tissue or organ.¹ Importantly, the IV contrast used in CT is distinct from the gadolinium-based IV contrast used in magnetic resonance imaging, meaning that there is no cross-reactivity between the two, which is important if the patient is allergic to one of them.

IV contrast is necessary for the evaluation of any kind of vascular disease, since it allows for easy identification of the blood vessel lumen.¹ In abdominal imaging, IV contrast is recommended in most cases.

■ ORAL CONTRAST

The primary benefit of oral contrast is its ability to distend the bowels to help distinguish them from adjacent abdominal structures.

doi:10.3949/ccjm.87a.19093

TABLE 1

Indications for intravenous contrast in abdominal and pelvic computed tomography

Intravenous contrast required

- Gastrointestinal conditions
 - Acute abdominal pain
 - Abdominal trauma
 - Abdominal mass
 - Abdominal infection
 - Gastrointestinal bleeding (if endoscopy is negative, use computed tomography angiography)
- Pancreatitis
- Liver cancer
- Cirrhosis
- Portal vein thrombosis
- Biliary obstruction
- Inflammatory bowel disease
- Small-bowel obstruction
- Appendicitis
- Diverticulitis
- Colitis
- Urinary tract conditions
 - Renal trauma
 - Pyelonephritis
 - Adrenal mass, cancer
 - Renal mass, cancer
 - Bladder mass, cancer

Vascular conditions (CT angiography required)

- Aortic dissection
- Abdominal aortic aneurysm
- Renovascular hypertension

Intravenous contrast not required

- Hematoma
- Bowel perforation/free air
- Nephrolithiasis
- Colon cancer screening (CT colonography)

Based on information in reference 3.

IV contrast poses a greater risk of nephropathy in patients with impaired renal function

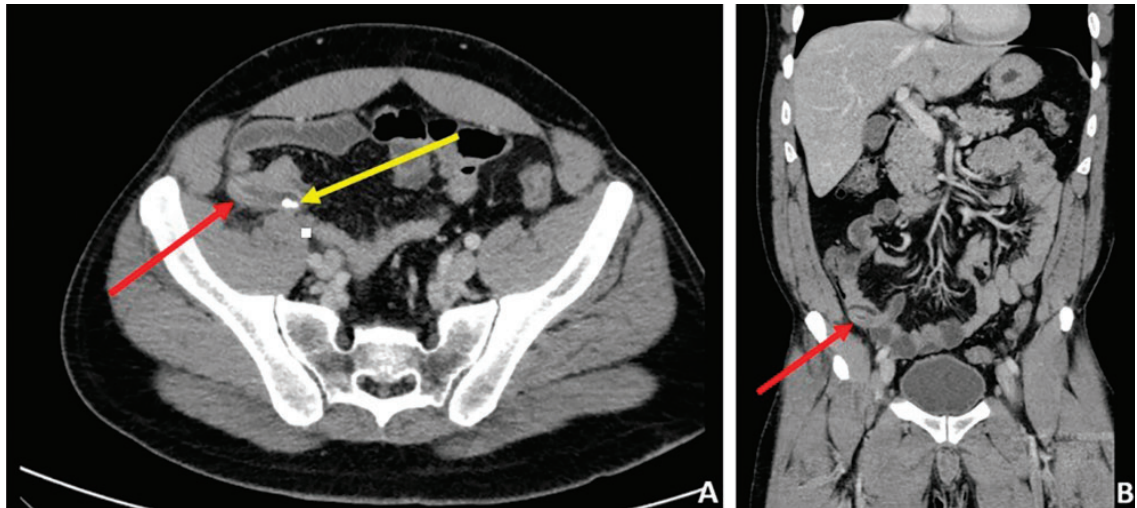

Figure 1. Computed tomography with intravenous contrast enhancement in a patient with right-lower-quadrant abdominal pain. Axial (A) and coronal (B) views reveal diffuse mural and periappendiceal edema, with thickening of the appendix (red arrows). Coarse calcification within the appendix (yellow arrow) likely represents an appendicolith.

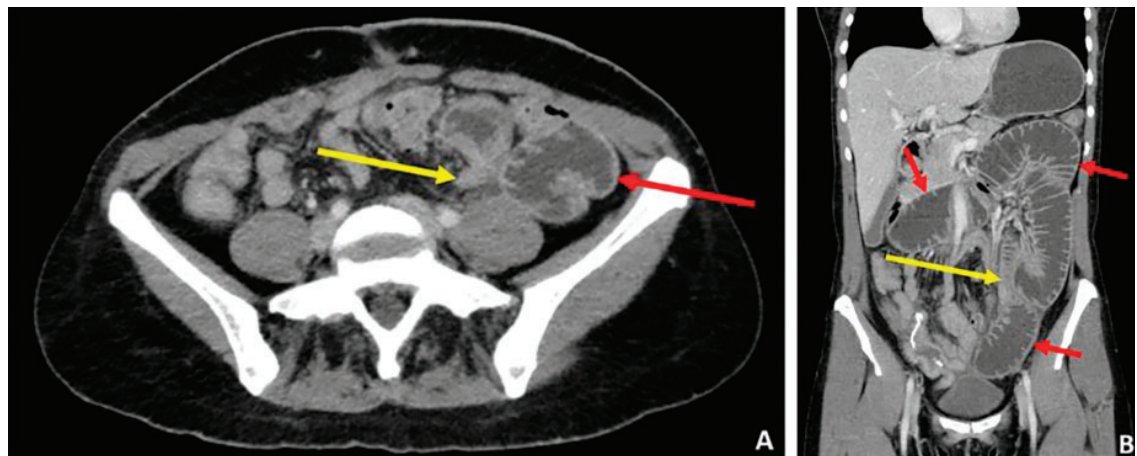

Figure 2. Computed tomography with a neutral oral contrast agent. Axial (A) and coronal (B) views reveal multiple loops of dilated bowel (red arrows) with a transition point—ie, site of sudden luminal narrowing (yellow arrows)—in the left lower quadrant, findings consistent with a small-bowel obstruction.

The decision to use contrast depends on the diagnosis suspected

Oral contrast comes in two forms: neutral or positive. Neutral oral contrast consists of water or a dilute, low-attenuation solution that mirrors water. Positive oral contrast is an iodinated (ie, gastrografin) or barium-based solution with high attenuation that further demarcates bowel by opacification.

The advent of multidetector CT, which offers improved resolution, has made it easier to differentiate abdominal structures without the need for the opacification with positive oral contrast. As a result, some have argued

that neutral oral contrast may be preferable to positive oral contrast due to similar efficacy, cost-effectiveness, and easier patient tolerability.²

GENERAL INDICATIONS FOR CONTRAST USE IN ABDOMINOPELVIC CT

The decision to use contrast in abdominopelvic CT depends on the diagnosis suspected.

IV contrast is recommended in most cases (Table 1).³ It is useful in the evaluation of

infection (appendicitis, colitis, diverticulitis, pyelonephritis) (**Figure 1**); inflammation (pancreatitis, inflammatory bowel disease), masses and malignancies; and vascular abnormalities (gastrointestinal bleeding, aortic dissection, abdominal aortic aneurysm). However, IV contrast is not necessary to diagnose bowel perforations, nephrolithiasis, or hematomas.

In vascular imaging, the study of choice is CT angiography, which is timed so that the image is taken when the IV contrast reaches the arterial system, making it easier to identify active bleeding.

The use of oral contrast is more controversial.⁴⁻⁶ No clear consensus exists on the need for oral contrast, and expert opinion often drives current practices with regard to oral contrast use at academic medical centers.⁶ In general, when the primary reason for CT is to evaluate the liver, gallbladder, pancreas, spleen, adrenal glands, or urinary tract, oral contrast is unnecessary.

Alternatively, when evaluating the gastrointestinal lumen or bowel wall, oral contrast may be beneficial (**Figure 2**). However, oral contrast is not needed in the diagnosis of appendicitis or diverticulitis, even though both are luminal disorders.⁵

Bowel “illumination” achieved with positive oral contrast is useful when searching for “breaks” in the bowel wall, such as what would be seen with fistulas and perforations, or for identifying fluid collections or abscesses between loops of opacified bowel.

Conversely, neutral oral contrast is preferred when evaluating for mural abnormalities or a suspected gastrointestinal bleed, as positive contrast will opacify and mask the luminal surface, making it challenging to identify the bleeding source.⁴

In patients presenting with nonspecific abdominal complaints, some would argue that the addition of the use of oral contrast optimizes the diagnostic yield of abdominal CT.⁶ Woolen et al found that 89% of patients would prefer oral contrast if it had any diagnostic benefit.⁷ Thus, in patients undergoing abdominal CT for vague or nonspecific complaints, the addition of oral contrast to the study appears reasonable.

TABLE 2

Premedication regimens for patients allergic to intravenous contrast

Elective (12- or 13-hour) regimen

Oral regimens

Prednisone 50 mg at 13 hours, 7 hours, and 1 hour before contrast administration, with or without diphenhydramine^a 50 mg 1 hour before contrast administration

Methylprednisolone 32 mg at 12 and 2 hours before contrast administration, with or without diphenhydramine^a 50 mg 1 hour before contrast

Intravenous regimen (for patients unable to take medications by mouth)

Hydrocortisone 200 mg at 13 hours, 7 hours, and 1 hour before contrast administration, with or without diphenhydramine^a 50 mg 1 hour before contrast administration

Emergency regimen

Methylprednisolone 40 mg or hydrocortisone 200 mg immediately, then every 4 hours until contrast administration, with or without diphenhydramine^a 50 mg 1 hour before contrast administration

^a The addition of diphenhydramine is optional. Evidence on its value is mixed.

Based on information in reference 8.

ADVERSE EFFECTS OF CONTRAST

IV contrast carries a risk of an allergic reaction (incidence 0.6%), which can manifest as urticaria, pruritus, bronchospasm with wheezing, or anaphylactic shock.⁸ Several premedication regimens consisting of a steroid with or without an antihistamine are available for at-risk patients (**Table 2**).⁸

Risk of nephropathy

Another concern with IV contrast is its use in patients with underlying renal disease. These patients are at risk for developing contrast-induced nephropathy (CIN), which is an acute kidney injury (AKI) that develops within 48 hours of IV contrast administration. The diagnosis is fairly controversial, with some studies having found similar rates of AKI in patients undergoing CT with and without IV contrast.⁹ IV contrast is considered unlikely to cause nephropathy in patients with normal renal function, but

can cause CIN in those with impaired renal function.⁸

Current guidelines for IV contrast administration are based on the estimated glomerular filtration rate (eGFR).^{8,9} In general, patients with an eGFR of at least 30 mg/dL can receive IV contrast, whereas those with an eGFR less than 30 mg/dL (corresponding to stage 4 chronic kidney disease) are at high risk for renal failure. In these patients, a discussion should be held regarding the high probability of progression to end-stage renal disease, requiring dialysis.

Preventive measures to minimize the risk of contrast-induced nephropathy involve giving IV fluids at 100 mL/hour for 6 hours before and after contrast administration.^{8,9} Historically, sodium bicarbonate and *N*-acetylcysteine have been used as adjunctive agents, al-

though there is a lack of evidence supporting their use.^{8,9}

Risks of oral contrast agents

Oral contrast is generally safe and well tolerated, although some patients can experience bothersome symptoms. Neutral contrast agents may contain osmotically active substances that can promote loose stools or diarrhea. Of the positive oral contrast agents, iodinated agents should be avoided in patients at risk for aspiration, as they can cause aspiration pneumonitis. Barium-based oral contrast agents should be avoided in patients with suspected perforations (can cause mediastinitis or peritonitis) or bowel obstruction, as retained barium can harden to form a “barolith,” worsening the obstruction and requiring endoscopic or even surgical removal.¹⁰

REFERENCES

1. Purysko CP, Renapurkar R, Bolen MA. When does chest CT require contrast enhancement? *Cleve Clin J Med* 2016; 83(6):423–426. doi:10.3949/ccjm.83a.15037
2. Koo CW, Shah-Patel LR, Baer JW, Frager DH. Cost-effectiveness and patient tolerance of low-attenuation oral contrast material: milk versus VoLumen. *AJR Am J Roentgenol* 2008; 190(5):1307–1313. doi:10.2214/AJR.07.3193
3. American College of Radiology. ACR appropriateness criteria. Accessed September 1, 2020. <https://www.acr.org/Clinical-Resources/ACR-Appropriateness-Criteria>.
4. Kammerer S, Höink AJ, Wessling J, et al. Abdominal and pelvic CT: is positive enteric contrast still necessary? Results of a retrospective observational study. *Eur Radiol* 2015; 25(3):669–678. doi:10.1007/s00330-014-3446-9
5. Ramalingam V, Bates DD, Buch K, et al. Diagnosing acute appendicitis using a nonoral contrast CT protocol in patients with a BMI of less than 25. *Emerg Radiol* 2016; 23(5):455–462. doi:10.1007/s10140-016-1421-2
6. Pickhardt PJ. Positive oral contrast material for abdominal CT: current clinical indications and areas of controversy. *AJR Am J Roentgenol* 2020; 1–10. doi:10.2214/AJR.19.21989. Epub ahead of print.
7. Woolen SA, Maturen KE, Nettles A, et al. Patient-centered assessment of the value of oral contrast material. *J Am Coll Radiol* 2017; 14(12):1626–1631. doi:10.1016/j.jacr.2017.06.036
8. American College of Radiology. ACR manual on contrast media. <https://www.acr.org/Clinical-Resources/Contrast-Manual>. Accessed September 1, 2020.
9. Wichmann JL, Katzberg RW, Litwin SE, et al. Contrast-induced nephropathy. *Circulation* 2015; 132(20):1931–1936. doi:10.1161/CIRCULATIONAHA.115.014672
10. Kurer MA, Davey C, Chintapatla S. Intestinal obstruction from inspissated barium (barolith): a systematic review of all cases from 1950 to 2006. *Colorectal Dis* 2008; 10(5):431–439. doi:10.1111/j.1463-1318.2008.01503.x

Address: Mark Radetic, MD, University of Florida Shands Hospital, Department of Gastroenterology, Hepatology, & Nutrition, 1600 SW Archer Road, Gainesville, FL 32610; mark.radetic@medicine.ufl.edu